

A Low-Risk HPV-Associated Well-Differentiated Squamous Cell Carcinoma of the Cervix with Low-Grade Squamous Intraepithelial Lesion Morphology: Clinical and Pathologic Diagnostic Difficulties and Review of the Literature

Deniz ATES¹ , Esra Nur SAHIN² , Kubra KATIPOGLU³ , Alp USUBUTUN¹ 

¹Department of Pathology, Hacettepe University, Faculty of Medicine, ANKARA, TÜRKİYE

²Clinics of Pathology, Diskapi Research and Educational Hospital, ANKARA, TÜRKİYE

³Department of Pathology, University of Health Sciences, Ankara Bilkent City Hospital, ANKARA, TÜRKİYE

Türk Patoloji Derg 2024, 40:196-201

Received: 14.12.2023 Accepted: 06.03.2024 Published Online: 21.03.2024

ABSTRACT

Approximately 95% of cervical squamous cell carcinomas are associated with high-risk HPV, with a small number of HPV-independent tumors. However, low-risk HPV types have also been detected in rare cervical squamous cell carcinomas. Low-grade squamous intraepithelial lesion-related changes are a rare morphologic finding in cervical squamous cell carcinoma. We present the case of a 30-yr-old woman who presented with pelvic pain and foul-smelling vaginal discharge showing an exophytic lesion protruding from the cervix. Repeated superficial biopsies showed a low-grade squamous intraepithelial lesion (LSIL) characterized by binucleation and koilocytosis. Chromogenic in-situ hybridization revealed the presence of HPV6/11. The absence of high-risk HPV was confirmed by PCR. After following the patient for nine months without intervention, type III hysterectomy and bilateral pelvic paraaortic lymphadenectomy were performed. Microscopic examination showed well-differentiated squamous cell carcinoma with solid epithelial islands and extensive eosinophilic cytoplasm without pleomorphism. HPV 6 and 11 were also detected with chromogenic in-situ hybridization. Neoplasm invaded the full-thickness of the cervical wall and infiltrated the vagina, parametrium, the proximal ureter and bladder. The patient who received chemoradiotherapy is disease-free at 36 months follow-up. Low-risk HPV-related well-differentiated invasive squamous lesions exist, and such lesions could be a diagnostic pitfall for gynecologists and pathologists; in these cases, radiologic-pathologic correlation and radiologic guided biopsy are mandatory.

Keywords: Cervix, Condylomatous carcinoma, HPV, Koilocytosis, Squamous cell carcinoma

INTRODUCTION

According to data from the International Agency for Research on Cancer (IARC), cervical cancer is the 4th most common cancer in women globally. Around 80-90% of cervical cancers are squamous cell carcinomas. In the most recent World Health Organization classification, cervical squamous cell carcinomas are categorized as either “HPV-associated” or “HPV-independent” (1). Around 95% of cervical squamous cell carcinomas are HPV-associated, and almost all are high-risk HPV types (especially type 16 and 18). However, low-risk HPV types (types 6 and 11) have also been detected in a very small number of cervical squamous cell carcinomas (1-4).

In the literature, some cases are called condylomatous carcinoma similar to the presented case (Table I). Cases referred to as condylomatous carcinoma in the literature make up a highly heterogeneous group. In these reports,

the HPV types and morphologies differ widely. Those with high-risk HPV and low-risk HPV or with both, and with or without poorly differentiated morphology, are named condylomatous (warty) carcinoma (3-8). For this reason, in this presentation we preferred to use the terminology “low-risk HPV-associated well-differentiated squamous cell carcinoma (SCC) of the cervix with koilocytotic morphology” as Lui et al. mentioned in their study (3).

“Low-risk HPV-associated well-differentiated SCC of the cervix with koilocytotic morphology” is a rare variant of cervical squamous cell carcinomas. Some authors also refer to low-risk HPV-associated tumors with exophytic or verruco/papillary growth patterns (2, 3). Histopathologic features are characterized by well-differentiated areas with vacuolization and koilocytosis that mimic condylomas. Well-differentiated invasive squamous islands are seen in the stroma. Prognostic data for this variant, especially

Table I: Clinicopathological characteristics of the patients were searched with the keyword condylomatous carcinoma in English literature. The patients with low-risk HPV type, negative p16, and binucleation on the surface epithelium and well-differentiated squamous islands, like our case, were shown.

Cases	Age	Stage	Histopathologic Features (According to provided photomicrographs)	p16	HPV-ISH	PCR
Masuda et al. (7) (1 case)	43	Not Available	Papillary formation, thick epithelium koilocytosis Prominent stromal invasion (Well differentiated squamous islands in the stroma)	(-)	Not Available	HPV6
Kim and Lee (8) (1 case)	75	FIGO IB1	Thickened squamous epithelium Koilocytotic atypia, Condylomatous fronds on the top Well-differentiated squamous invasion in the stroma	(-)	Not Available	HPV6, HPV42
Liu et al. (3) (3 cases)	44, 50, 51	Not Available	1 st Case: Biphasic low-grade and high-grade papillary SIL with microinvasion and LN metastasis 2 nd Case: Papillary SIL with superficial invasion 3 rd case: Fragments of papillary SIL	3 cases are (-)	Not Available	HPV 6
Rokutan-Kurata et al. (Case 3) (4) (1 case)	43	T1b1N1M0	Well differentiated squamous epithelium with papillary and condylomatous growth pattern and stromal invasion	(-)	Not Available	HPV 6
Our Case	30	FIGO IVA	Thickened epithelium: Papillomatous hyperplasia Koilocytosis Well differentiated, invasive solid squamous nests	(-)	HPV 6,11 (+)	Not Available

in the cervix, have been quite limited, with some studies showing a better prognosis (9,10).

This case was deemed worthy of presentation due to the development of cervical cancer with a low-risk HPV infection. This is challenging to recognize both clinically and morphologically. There is debate regarding the terminology, and its pathogenesis remains poorly defined. A clinicopathological-radiologic correlation is essential for the diagnosis.

CASE REPORT

A 30-year-old woman presented to the obstetrics clinic with complaints of menstrual irregularity, pelvic pain, and foul-smelling vaginal discharge for 3-months. An exophytic cervical papillary lesion completely involving the cervix was observed on examination. Punch biopsies were taken from the patient.

On microscopic examination, superficial cervical epithelial fragments were observed (Figure 1A). Papillomatous hyperplasia, parakeratosis/hyperkeratosis, and koilocytotic changes were seen on the surface (Figure 1B). There

was no HSIL morphology. Since the biopsy material was superficial, the subepithelial area was very limited, and no specific pathologic abnormality was observed in this limited stroma. Immunohistochemical studies showed patchy staining with p16 and wild-type staining with p53. Proliferative activity with Ki-67 was limited to the basal epithelial layer. Low-risk HPV (HPV 6/11) was detected by chromogenic in-situ hybridization (Figure 1C). According to the described morphological and immunohistochemical findings, the case was diagnosed as LSIL. After the biopsy, the patient was followed clinically and radiologically for 9 months. In the upper and lower abdomen CT of the patient at this period, a lesion originating from the cervix, with air and fluid components in the middle, and infiltrating the outside of the cervix and the lower end of the ureter, which could not be differentiated as benign or malignant, was observed. Due to radiological suspicion and the detection of a persistent lesion on the cervix at the 12-4 o'clock position during the gynecological examination, cervical LEEP was performed. Histopathological examination of the LEEP material revealed a thicker epithelium compared to the first biopsy. Verrucous hyperplasia, broad parakeratosis/

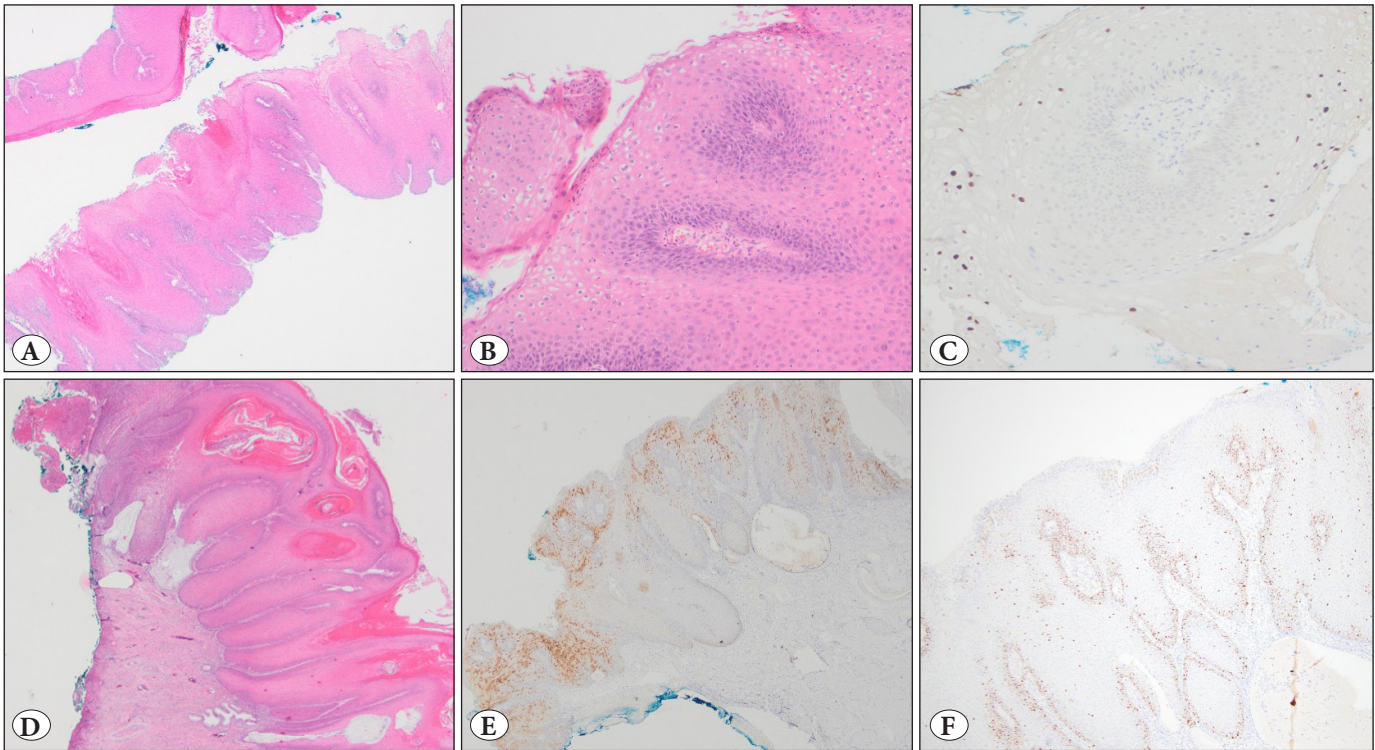

Figure 1: Superficial cervical epithelial fragments with papillomatous architecture at low power (A, H&E, 40x). Binucleation and koilocytosis were present in superficial biopsies (B, HE, 200x). Low-risk HPV (HPV 6/11) was detected by chromogenic in-situ hybridization (ISH) (C, Low-risk HPV-ISH, 200x). Papillomatous hyperplasia and hyperkeratosis were present in the LEEP biopsy (D, H&E, 40x). Immunohistochemical studies showed patchy staining with p16 (E, p16, 40x) and wild-type staining (patchy in the basal layer) with p53 (F, p53, 100x).

hyperkeratosis, and koilocytotic changes were observed on the epithelial surface (Figure 1D). The epithelium was devoid of dysmaturation, atypia, and mitosis. Although the subepithelial area was slightly deeper than the first biopsy, no invasion was detected in the subepithelial area. Immunohistochemical studies were also performed on the LEEP material. They showed results similar to the first biopsy (patchy pattern with p16 (Figure 1E), wild-type staining with p53 (Figure 1F), positivity in the basal epithelial layer with Ki-67). The case was again diagnosed as a low-grade lesion and interpreted as compatible with condyloma. It was reported that although an invasive focus could not be detected, the patient should be followed closely due to the superficial biopsy.

In the lower abdominal MRI performed at the same time as the second biopsy, a soft tissue mass with significant destruction of the cervix and infiltration of the parametrium and the bladder base with necrotic areas was observed. A type III hysterectomy and pelvic paraaortic lymph node dissections were performed. In the macroscopic examination, a mass 4 cm in diameter surrounded the cervical canal and showed deep full-thickness infiltration. Microscopic

examination showed a well-differentiated SCC, unlike the previous biopsies (Figure 2A,B). The tumor consisted of well-differentiated solid epithelial islands with extensive eosinophilic cytoplasm and no obvious pleomorphism (Figure 2B). Perineural invasion was detected (Figure 2C). Immunohistochemical studies were applied with p16 (Clone MX007; Dilution 1/200, Citrate, Acadia, California, USA) and p53 (Clone DO7; Dilution 1/600, Citrate, Leica, Newcastle, UK). HPV probes (Bond HPV 6/11 probe, Leica, Newcastle, UK) for HPV subtypes 6 and 11 were used for low-risk HPV identification by DNA in-situ hybridization. Immunohistochemical examination showed a wild-type reaction with p53 in neoplastic cells (Figure 2D). p16 was patchy positive (Figure 2E). Low-risk HPV (HPV 6/11) was detected in this biopsy with chromogenic in-situ hybridization (Figure 2F).

HPV PCR was also performed for high-risk HPV types. Sections were taken from the tumor containing formalin-fixed and paraffin-embedded block and collected into an RNase-free reaction tube. The instructions specified with the QIASymphony DSP Virus/Pathogen Kit, QIAGEN (Strasse 1, 40724 Hilden, GERMANY) were followed and

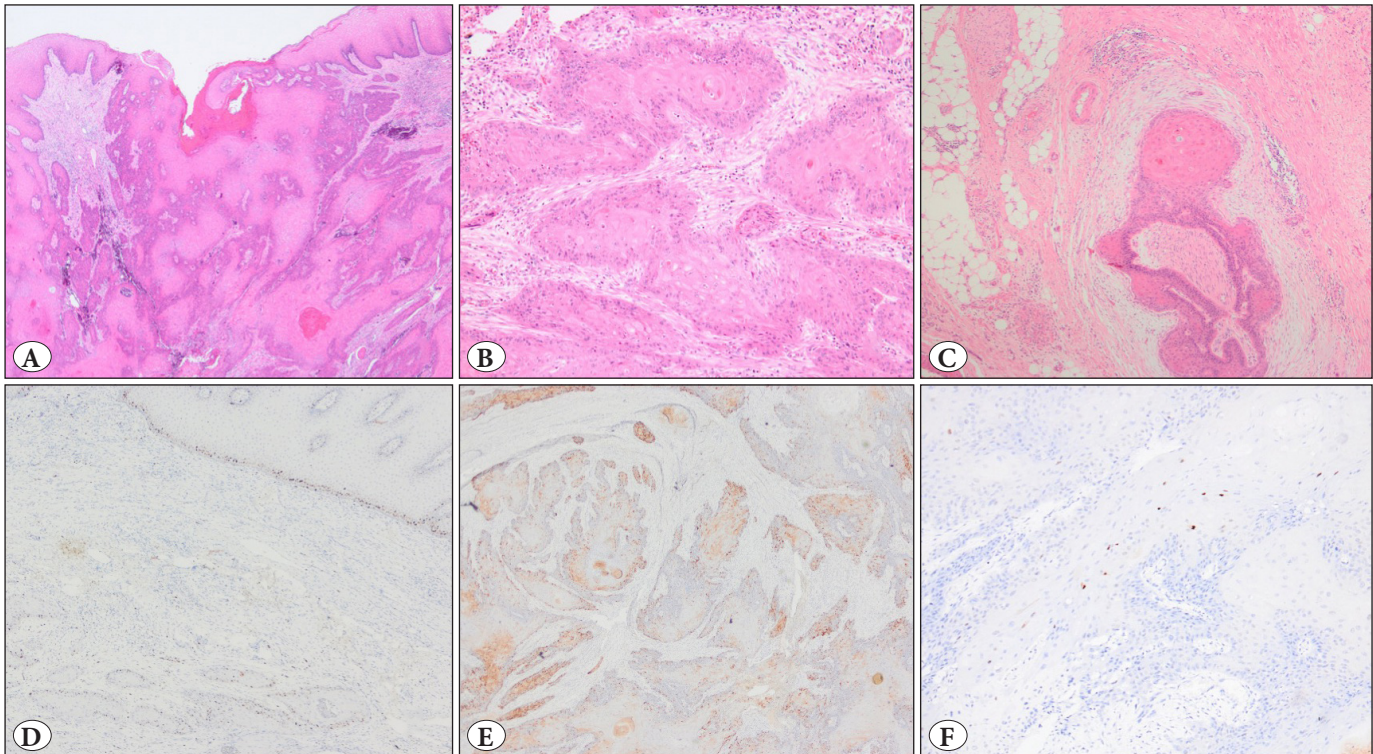

Figure 2: Hysterectomy showed a malignant epithelial tumor that invaded large areas under the epithelium (A, H&E, 100x). Well-differentiated squamous islands with extensive eosinophilic cytoplasm infiltrating the stroma (B, H&E, 200x). Deep parametrial and perineural invasions are present (C, H&E, 100x). Immunohistochemical studies showed wild-type staining (patchy staining in the basal layer of the infiltrative islands) with p53 (D, p53, 100x) and patchy staining with p16 (E, p16, 100x). Low-risk HPV (HPV 6/11) was detected by chromogenic in-situ hybridization (ISH) in the invasive squamous islands (F, Low-risk HPV-ISH, 200x).

cell lysis was performed. Subsequently protein denaturation occurred by increasing the temperature and adding protein kinase K. DNA precipitate was obtained by centrifugation. In the test applied to evaluate high-risk HPV, the QIA Screen HPV PCR Test was performed on DNA extracted from the patient's tumor tissue using the QIA Symphony automatic DNA isolation device on the QiaRotor gene platform. In this platform, the lower detection limit is defined as 255 copies for HPV 16, 456 copies for HPV 18 and 56, 4630 copies for HPV 31, 33, 35, 39, 45 51 59 68 and 46307 copies for other HPV types. In our case, the absence of high-risk HPV was confirmed by PCR.

Neoplastic cell clusters invaded the full-thickness of the cervical wall and infiltrated the vagina, parametrium, and proximal ureter and bladder. No metastatic lymph node was detected in the pelvic paraaortic lymph node dissection.

The latest biopsy revealed infiltrative islands that tested negative for p16 by immunohistochemistry and low-risk HPV-ISH positivity. The patient was diagnosed with "well-differentiated SCC developing with low-risk HPV". Thirty-

six months have passed after the patient's hysterectomy, and our patient has been living without the disease for 36 months. The patient received chemoradiotherapy during this period. The latest MRI scan showed no residual or metastatic disease.

DISCUSSION

Low-risk HPV-related squamous carcinomas, especially in the cervix are very rare. Some have called these lesions "condylomatous carcinoma" and the information about their histomorphology, immunophenotype, and epidemiological and prognostic data is limited. Case reports in the literature also show different characteristics (3-5 and 7-9). We searched cases with the keyword "condylomatous carcinoma" and those with "condylomatous features" in the English literature and encountered six patients and four articles demonstrating low-risk HPV typing, and reliable and negative p16 results consistent with HPV typing. These findings included hyperplastic/papillomatous epithelium with koilocytotic morphology on the surface, as well as well-differentiated invasive islands in the deep. Details of the cases in the literature and comparison with our case are

given in Table I. The ages of the patients were between 43 and 75 years. Our patient is 30 years old, and she is the youngest patient in the literature. The FIGO stage at the time of diagnosis is available in a small number of cases and is low in those cases.

In our case, the disease had progressed to an advanced stage due to the patient's late diagnosis. Our case highlights that these tumors can invade distant organs even when caused by a low-risk HPV strain. Masuda and colleagues reported a case of HPV 6-associated, rapidly progressive condylomatous carcinoma that was followed for three years by a smear diagnosis of LSIL and showed negative p16 and increased p53 positivity, with the authors speculating that p53 positivity could be related to the aggressive course (7). Our patient was at the FIGO IVa stage at the time of diagnosis, and p53 expression was not widespread; it had a wild-type staining pattern. Diagnostic difficulty was reported in one case, just like the presented case. Rokutan-Kurata M. et al.'s case 3 was diagnosed with LSIL by smear, and it took 2 years to reach a definitive diagnosis (4).

Cases referred to as condylomatous carcinoma in the literature are cases with exophytic protrusions from the cervix; morphologic features and HPV types are heterogeneous. For example, there is a case associated with high-risk HPV (5), a case in which HPV was never detected (6), and a case in which both high-risk and low-risk HPV were detected (11). In addition, the morphologic features are also heterogeneous. For example, in some cases, HSIL morphology secondary to high-risk HPV and poorly differentiated invasive islands dominate (5). In contrast, in some cases, LSIL morphology is characterized by koilocytosis in the surface epithelium and well-differentiated infiltrative islands dominate (3, 7 and 9). Because of this heterogeneity, we decided to name the presented case "low-risk HPV-associated well-differentiated SCC of the cervix with koilocytotic morphology" as Liu et al. mentioned in their study (3). Cases with cervical protrusion, koilocytotic changes, deep well-differentiated invasive islands, and low-risk HPV are summarized in Table I.

Low-risk HPV-associated cervical cancer is rare. In a recent large series of 670 cases of cervical squamous cell carcinoma, no low-risk HPV-associated SCC was found (12). Incidence of low-risk HPV-associated cancer is less than 1% in large datasets (2,13). To our knowledge, there is no detailed study in the English literature that describes the pathogenesis of low-risk HPV-associated cancers. There has been a brief discussion on this topic. In their study, Dovey de la Cour et al. concluded that "this finding is likely due to co-infection with an unrecognized oncogenic HPV

type" (13). According to a retrospective global review of HPV genotyping in invasive cervical cancer, it is uncertain how some HPV types, including HPV 6 or 11, cause cancer. Although these types were infrequently found in cervical SCC, the widely known causality could not be conclusively proven (14). Perhaps for this reason, HPV 6 and 11 were reclassified from group 2B (possibly carcinogenic to humans) to group C (not classifiable as carcinogenic to humans) in 2007 and 2012, respectively, according to the IARC monographs (15, 16), and their carcinogenic potential was reduced. However, since the part of our tumor that protrudes from the cervix shows changes indicative of HPV infection, such as koilocytosis and binucleation, we suspect that low-risk HPV does not hang around there and that the tumor is most likely HPV-associated. A recent publication stated that "The genomic similarities between HPV6/11 and HPV16 mainly involved the E7 gene, indicating a limited ability to block cell differentiation" (17).

From the morphologic point of view, there are some issues that must be clarified. Verrucous carcinoma was included in the differential diagnosis due to having both papillomatous/verrucous protrusions on initial biopsies and well-differentiated squamous islands in the radical material. However, low-risk HPV was detected in the malignancy in the presented patient. The HPV results were shown to be negative in nearly all verrucous carcinomas of the anogenital system in the literature when strict histological criteria were applied (18,19). In addition, verrucous carcinoma is unlikely to exhibit binucleation or halo. With the knowledge in conjunction, verrucous carcinoma was ruled out. Additionally, it exhibits morphologic alterations similar to condylomas and LSILs, such as binucleation and koilocytosis.

The follow-up period of the patient is 36 months, and the patient has been living without the disease for 36 months. Recent MRI revealed no findings suggestive of recurrent mass or distant metastasis.

In conclusion, a low-risk HPV-associated well-differentiated cervix SCC with koilocytotic morphology is a tumor that should be included in the differential diagnosis with benign lesions such as condyloma. It provides a diagnostic challenge for both clinicians and pathologists. Keep in mind that in squamous cell carcinomas with low-risk HPV, koilocytic changes and condyloma-like surface features might be found, and the presence or absence of a residual lesion after a biopsy should be investigated. When condyloma-like morphology is detected in an equivocal case, clinic-pathologic and radiologic correlation is required to avoid falling into the diagnostic trap.

Conflict of Interest

The authors declare that they have no conflict of interest for this article.

Acknowledgement

This research did not receive any grant or support from funding agencies in the public, commercial, or not-for-profit sectors. This project has neither been presented at any congress nor has its abstract been submitted anywhere.

Ethics Approval

Not applicable, anonymity of the patients' and their confidentiality was preserved.

Authorship Contributions

DAO, ENS and KK compiled pathological data and wrote the manuscript. DAO and AU held the discussion and provided feedback. All authors read and approved the manuscript.

REFERENCES

1. The WHO Classification of Tumors Editorial Board. WHO Classification of Tumors of Female Reproductive Organs. Lyon: International Agency for Research on Cancer, 5th ed; 2020.
2. Guimerà N, Lloveras B, Lindeman J, Alemany L, van de Sandt M, Alejo M, Hernandez-Suarez G, Bravo IG, Molijn A, Jenkins D, Cubilla A, Muñoz N, de Sanjose S, Bosch FX, Quint W; RIS HPV TTHPV VVAPO study groups. The occasional role of low-risk human papillomaviruses 6, 11, 42, 44, and 70 in anogenital carcinoma defined by laser capture microdissection/PCR methodology: results from a global study. *Am J Surg Pathol.* 2013;37:1299-310.
3. Liu MZ, Hung YP, Huang EC, Howitt BE, Nucci MR, Crum CP. HPV 6-associated HSIL/Squamous Carcinoma in the Anogenital Tract. *Int J Gynecol Pathol.* 2019;38:493-7.
4. Rokutan-Kurata M, Minamiguchi S, Kataoka T, Abiko K, Mandai M, Haga H. Uterine cervical squamous cell carcinoma without p16 (CDKN2A) expression: Heterogeneous causes of an unusual immunophenotype. *Pathol Int.* 2020;70:413-21.
5. Landeyro J, Gutiérrez-Fornés C, Sirvent JJ. Warty (condylomatous) carcinoma of the cervix with extension to the endometrial cavity. *Int J Gynaecol Obstet.* 2011;112:66-7.
6. Yordanov AD, Ivanov I, Dineva T, Slavchev S, Kostov S, Strashilov S, Konsoulova A. Warty carcinoma of the uterine cervix: A virus-induced disease? *Arch Med Sci.* 2020;18:1248-52.
7. Masuda M, Abiko K, Minamiguchi S, Murakami R, Baba T, Koniishi I. Case of rapidly progressing condylomatous squamous cell carcinoma of the uterine cervix associated with low-risk human papillomavirus type 6. *J Obstet Gynaecol Res.* 2018;44:583-7.
8. Kim H, Lee C. p16-negative warty carcinoma of the uterine cervix with superficial invasion to the endometrium: A case report focusing on diagnostic pitfalls. *Case Rep Clin Pathol.* 2017;4:12-5.
9. Kurman RJ, Toki T, Schiffman MH. Basaloid and warty carcinomas of the vulva. Distinctive types of squamous cell carcinoma frequently associated with human papillomaviruses. *Am J Surg Pathol.* 1993;17:133-45.
10. Kurman RJ, Ronnett BM, Sherman ME, Wilkinson EJ. Tumors of the cervix. In: RJ Kurman, BM Ronnett, ME Sherman, EJ Wilkinson (eds). *Atlas of Tumor Pathology. Series 4. Tumors of the Cervix, Vagina and Vulva.* Washington, DC: AFIP, 2010; 67-254.
11. Cho NH, Joo HJ, Ahn HJ, Jung WH, Lee KG. Detection of human papillomavirus in warty carcinoma of the uterine cervix: comparison of immunohistochemistry, in situ hybridization and in situ polymerase chain reaction methods. *Pathol Res Pract.* 1998;194:713-20.
12. Stolnicu S, Allison D, Praiss AM, Tessier-Cloutier B, Momeni Boroujeni A, Flynn J, Iasonos A, Serrette R, Hoang L, Patrichi A, Terinte C, Pesci A, Mateoiu C, Lastra RR, Kiyokawa T, Ali-Fehmi R, Kheil M, Oliva E, Devins KM, Abu-Rustum NR, Soslow RA. Incidence and clinicopathologic characteristics of human papillomavirus-independent invasive squamous cell carcinomas of the cervix: A morphologic, immunohistochemical, and human papilloma-virologic study of 670 cases. *Am J Surg Pathol.* 2023;47:1376-89.
13. Dovey de la Cour C, Guleria S, Nygård M, Trygvadóttir L, Sigurdsson K, Liaw KL, Hortlund M, Lagheden C, Hansen BT, Munk C, Dillner J, Kjaer SK. Human papillomavirus types in cervical high-grade lesions or cancer among Nordic women-Potential for prevention. *Cancer Med.* 2019;8:839-49.
14. de Sanjose S, Quint WG, Alemany L, Geraets DT, Klaustermeier JE, Lloveras B, et al; Retrospective International Survey and HPV Time Trends Study Group. Human papillomavirus genotype attribution in invasive cervical cancer: A retrospective cross-sectional worldwide study. *Lancet Oncol.* 2010;11:1048-56.
15. International Agency for Research on Cancer IARC Monographs on the Evaluation of Carcinogenic Risks to Humans Volume 90. Lyon, France: IARC; 2009 Available from: <https://publications.iarc.fr/108>
16. International Agency for Research on Cancer. IARC monographs on the evaluation of carcinogenic risks to humans, volume 100 B. A review of human carcinogens: Biological agents. Lyon, France: IARC; 2012 Available from: <https://publications.iarc.fr/119>
17. Silva LLD, Teles AM, Santos JMO, Souza de Andrade M, Medeiros R, Faustino-Rocha AI. Malignancy associated with low-risk HPV6 and HPV11: A systematic review and implications for cancer prevention. *Cancers (Basel).* 2023;15:4068.
18. Zidar N, Langner C, Odar K, Hošnjak L, Kamarádová K, Daum O, Pollheimer MJ, Košorok P, Poljak M. Anal verrucous carcinoma is not related to infection with human papillomaviruses and should be distinguished from giant condyloma (Buschke-Löwenstein tumour). *Histopathology.* 2017;70:938-45.
19. del Pino M, Bleeker MC, Quint WG, Snijders PJ, Meijer CJ, Steenberg RD. Comprehensive analysis of human papillomavirus prevalence and the potential role of low-risk types in verrucous carcinoma. *Mod Pathol.* 2012;25:1354-63.